# Median Nerve



ISSH ACADEMICS



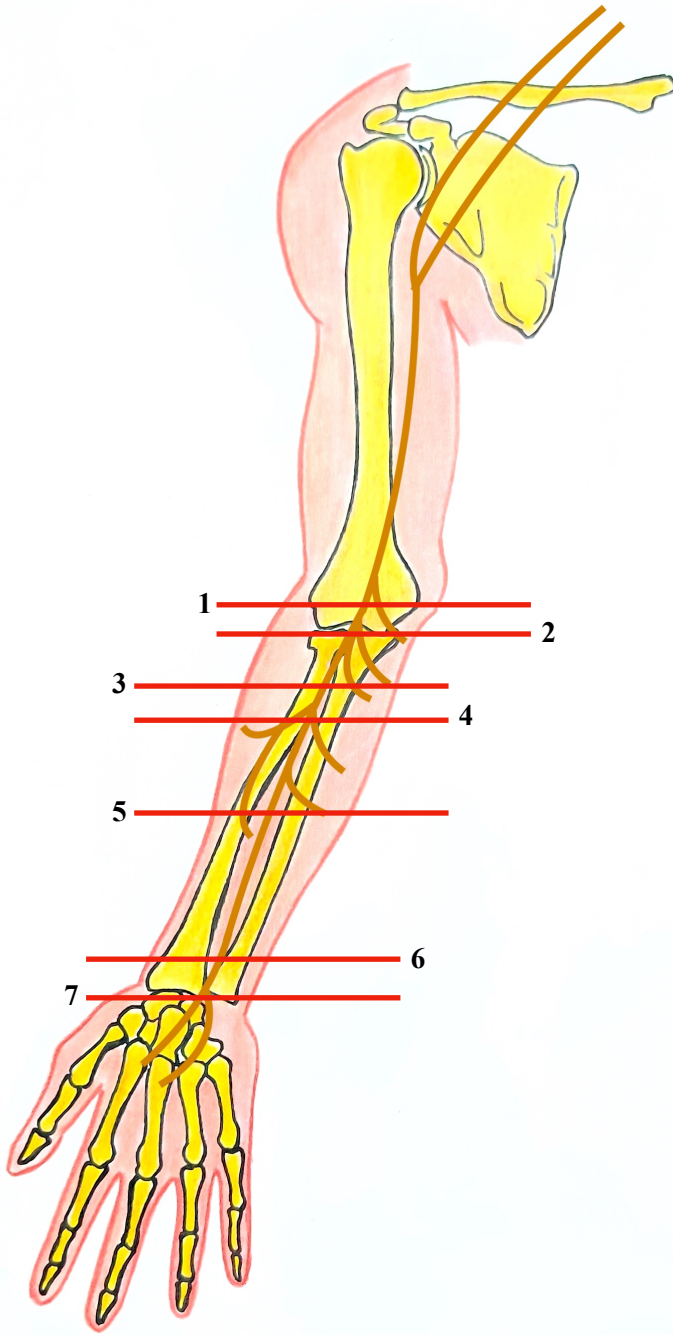

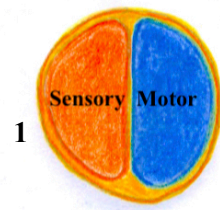

1



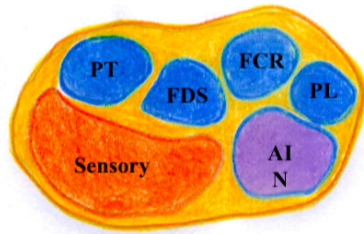

2



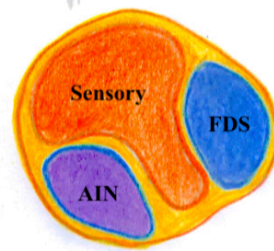

3



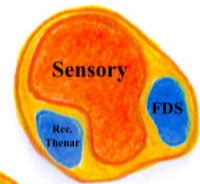

4



5



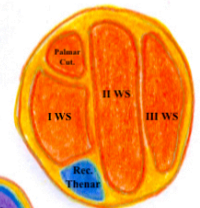

6

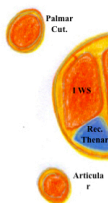

7

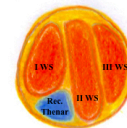

- PT- Pronator Teres
- FCR- Flexor Carpi Radialis
- FDS- Flexor Digitorum Superficialis
- PL- Palmaris Longus
- AIN- Anterior Interosseous Nerve
- FDP- Flexor Digitorum Profundus
- Rec. Thenar- Recurrent Thenar
- WS- Webspace
- Palmar Cut.- Palmar Cutaneous
- PQ- Pronator Quadratus

# Ulnar Nerve



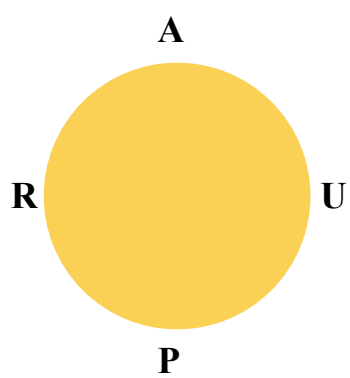

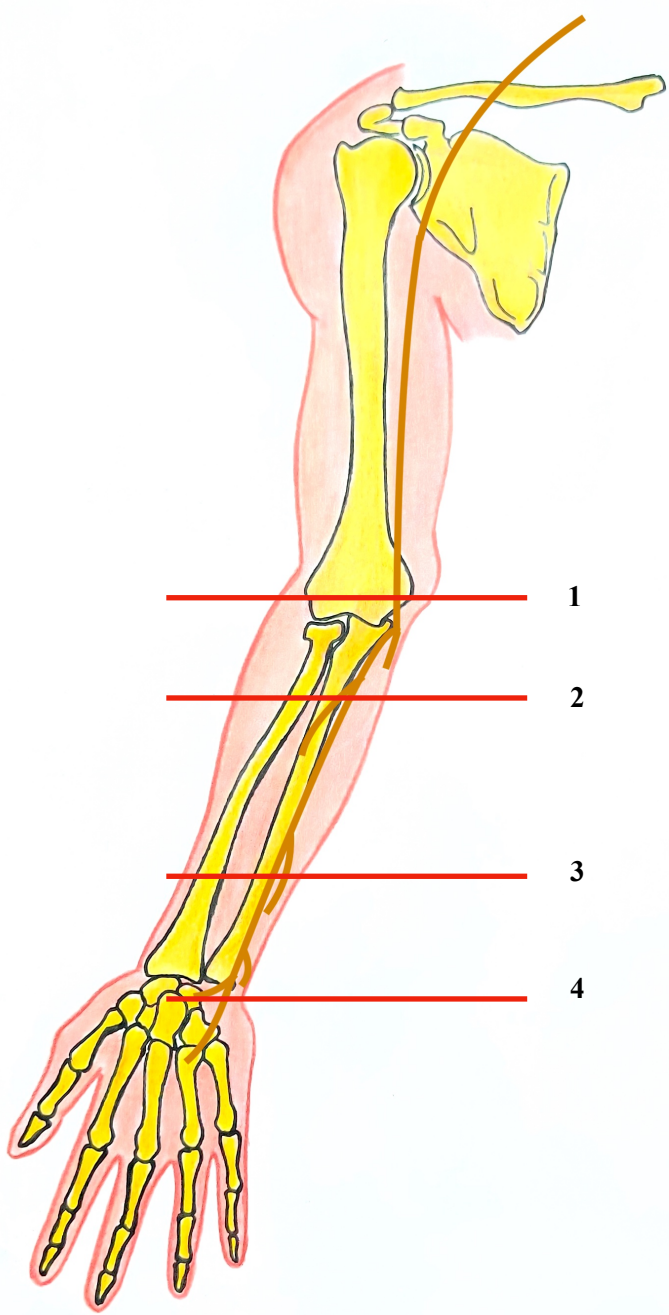

1



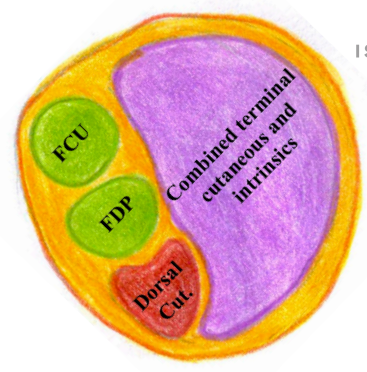

2



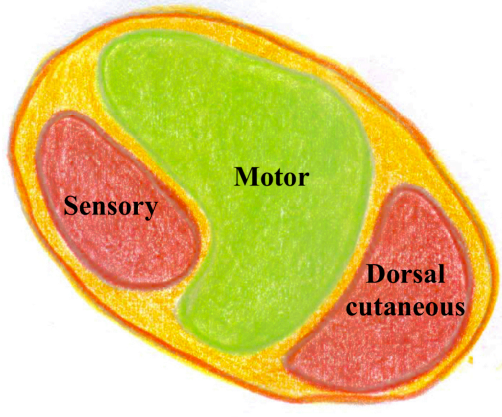

3

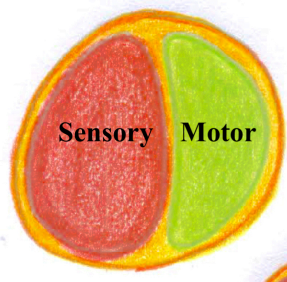

4



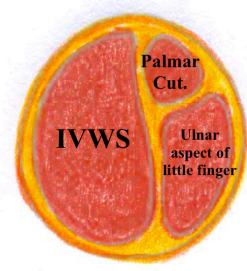

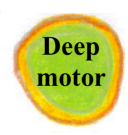

FCU- Flexor Carpi Ulnaris  
 FDP- Flexor Digitorum Profundus  
 Palmar Cut.- Palmar Cutaneous Nerve  
 Dorsal Cut.- Dorsal Cutaneous Nerve

Musculocutaneous Nerve

ISSH ACADEMICS



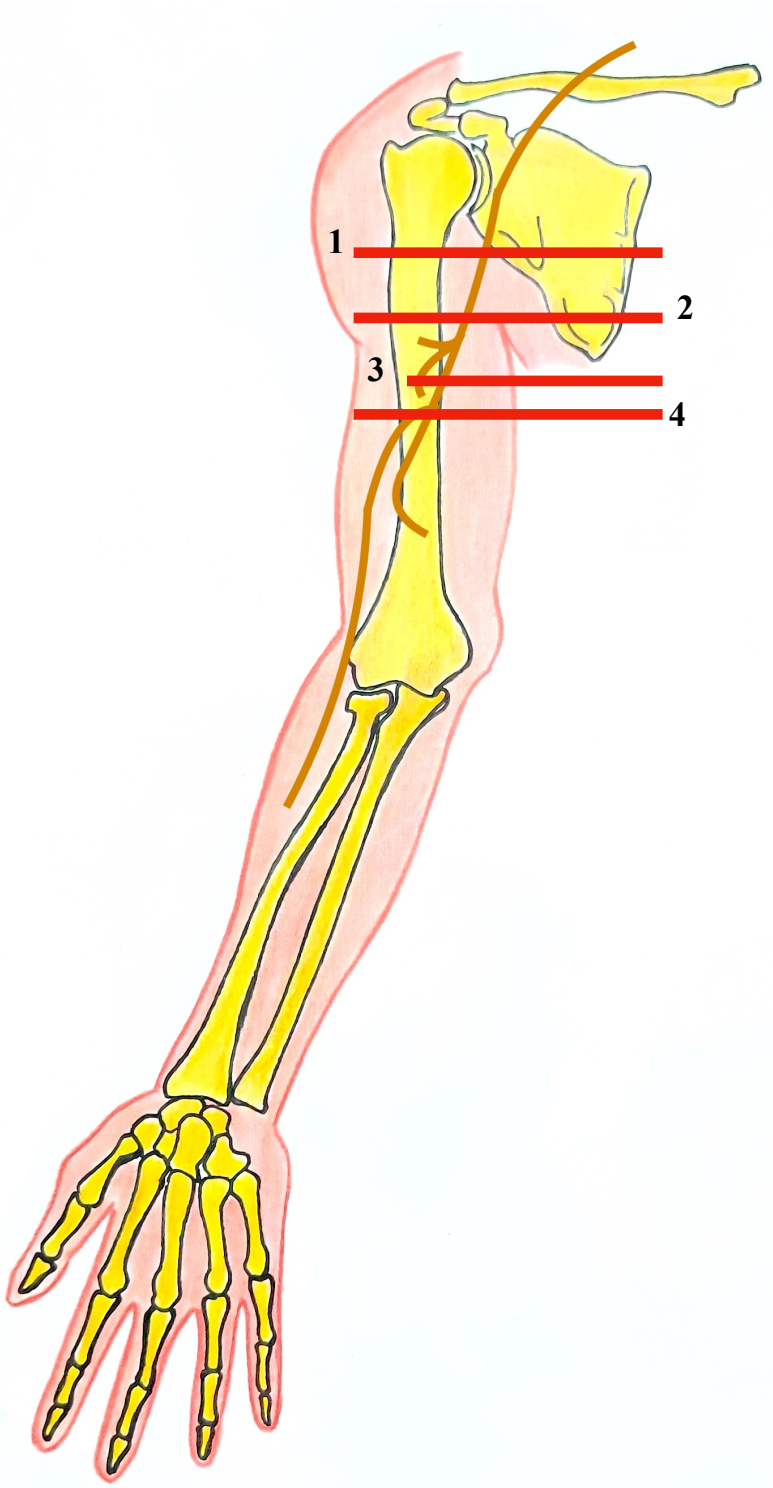

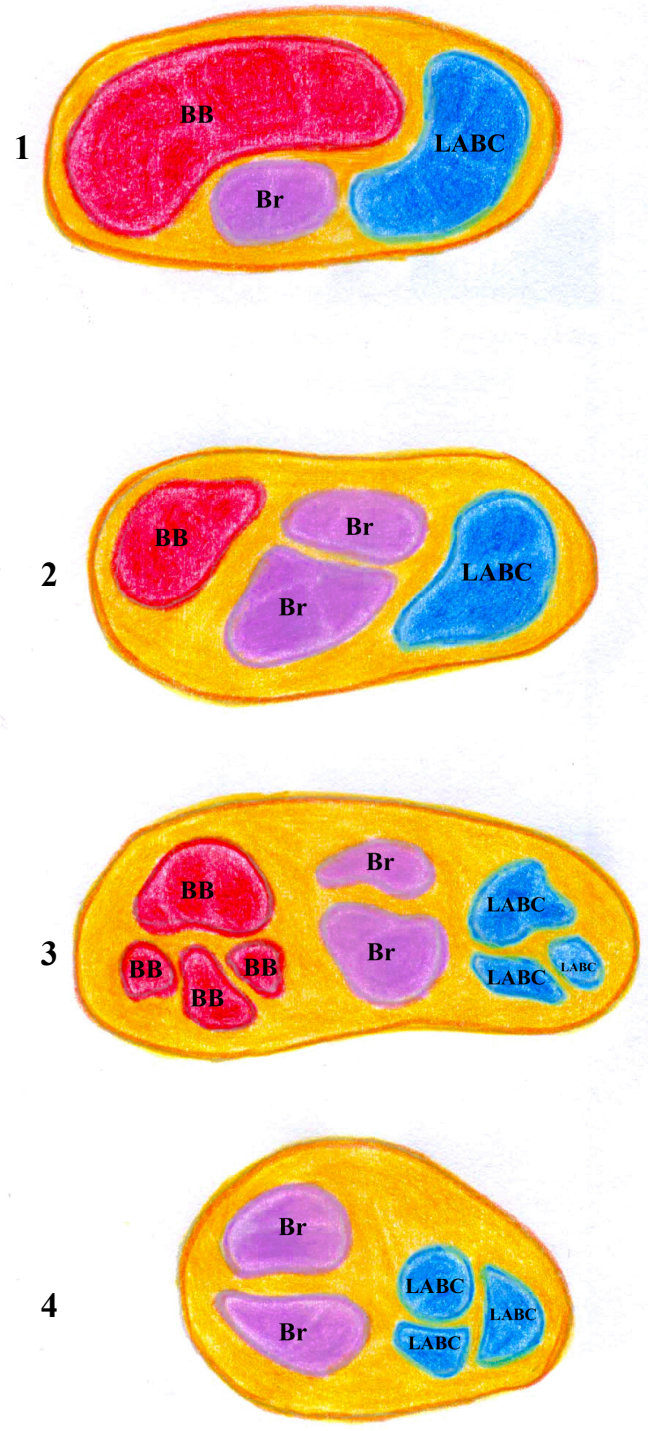

BB- Biceps Brachii  
 BR- Brachialis  
 LABC- Lateral Ante-Brachial Cutaneous Nerve

Axillary nerve

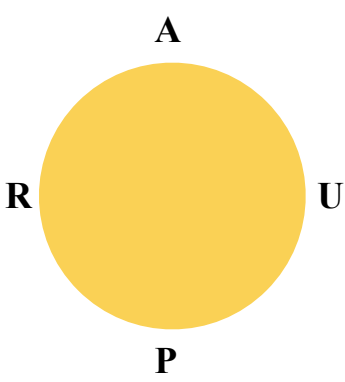

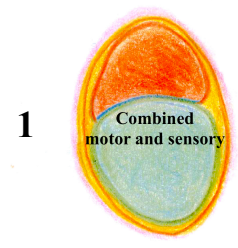

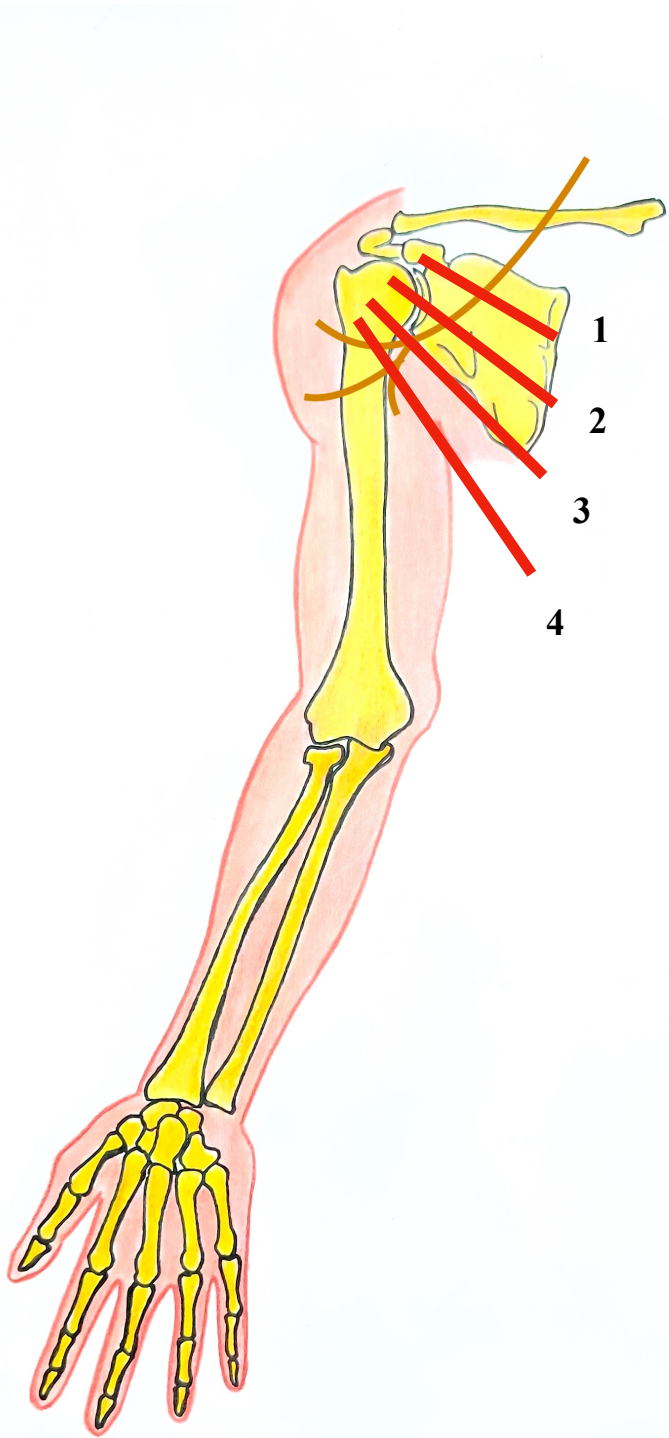

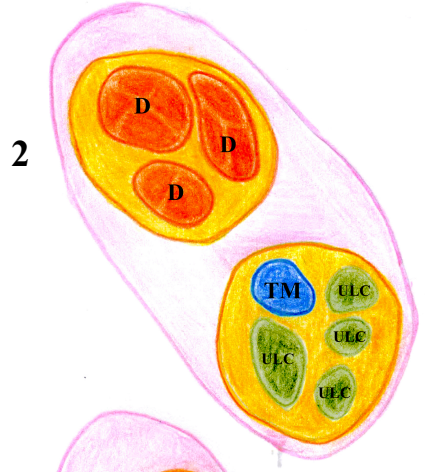

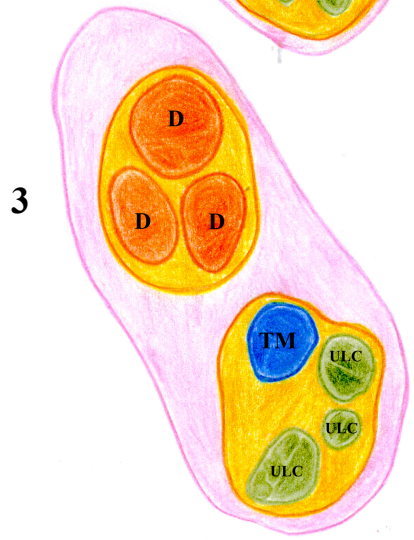

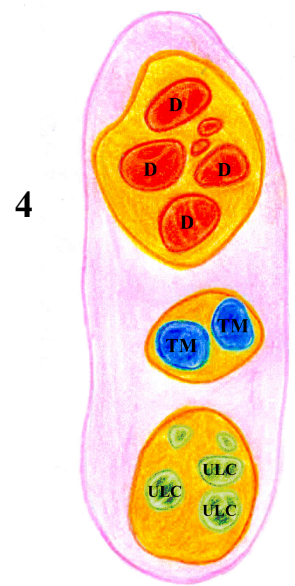

D- Deltoid  
 TM- Teres Minor  
 ULC- Upper Lateral Cutaneous Nerve





**Radial Nerve**



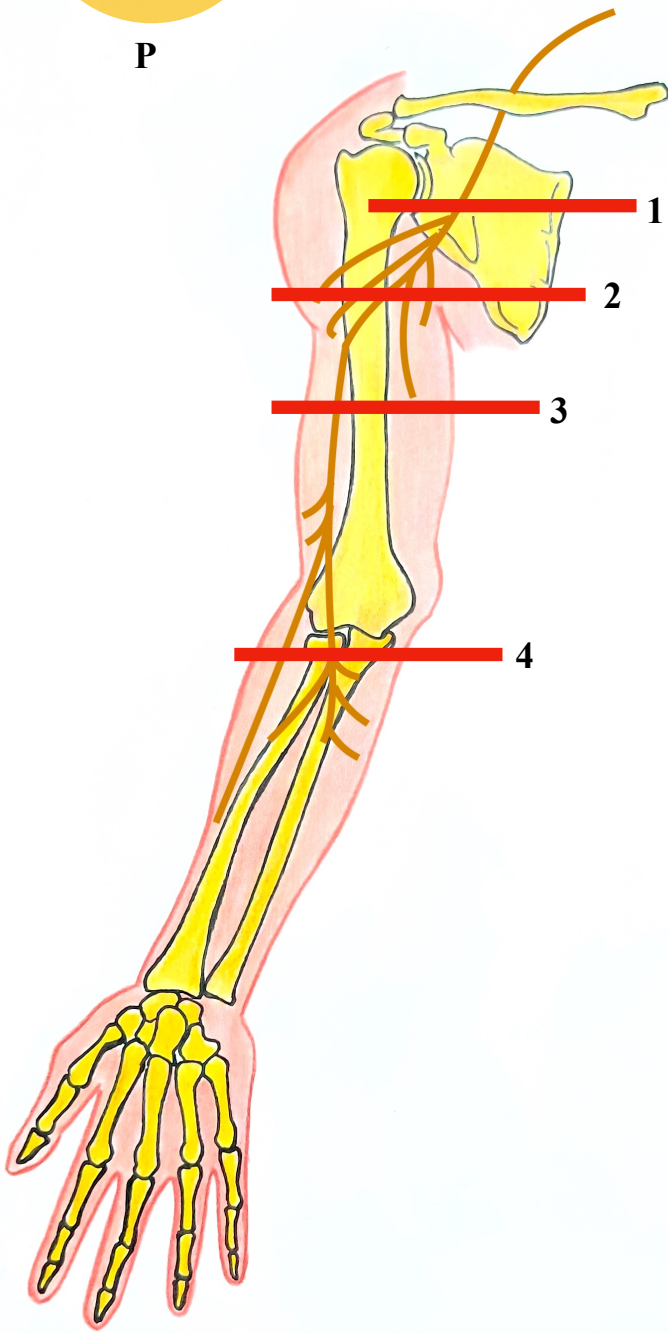

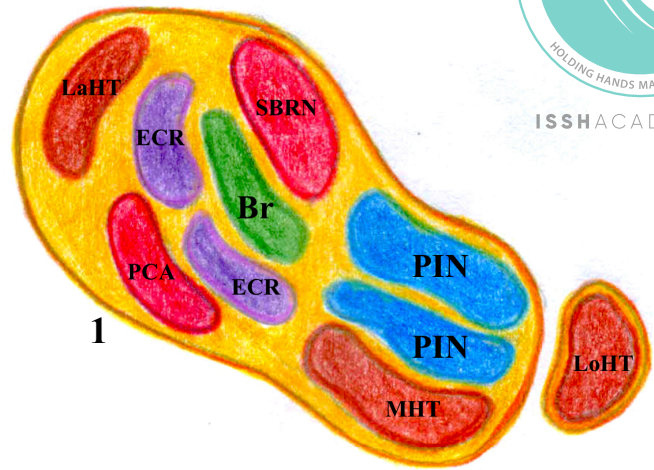

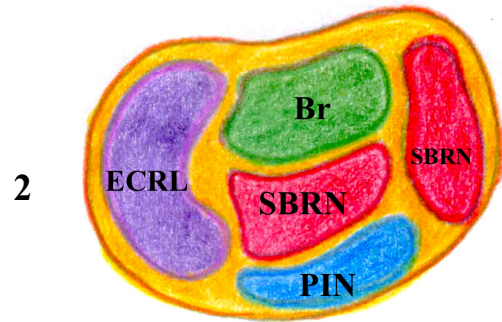

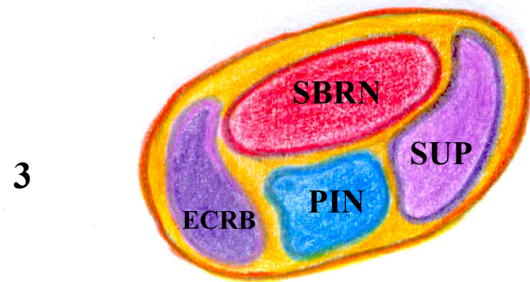

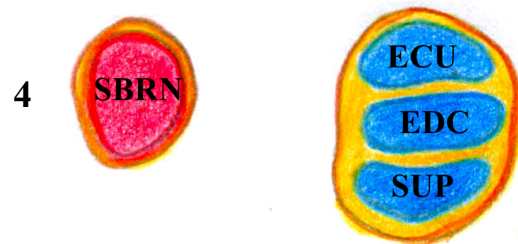

- LoHT- Long Head of Triceps
- MHT- Medial Head of Triceps
- LHT- Lateral head of Triceps
- PCA- Posterior Cutaneous Nerve of arm
- ECR(L/B)- Extensor Carpi Radialis(Longus/Brevis)
- BR- Brachioradialis
- SUP-Supinator
- PIN- Posterior Interosseous Nerve
- SBRN- Superficial Branch of Radial Nerve
- ECU- Extensor Carpi Ulnaris
- EDC- Extensor Digitorum Communis

Dr. Vigneswaran V

## References:

1. SUNDERLAND S. The intraneural topography of the radial, median and ulnar nerves. *Brain*. 1945;68:243-299. doi:10.1093/brain/68.4.243
2. Chiarapattanakom P, Leechavengvongs S, Witoonchart K, Uerpairojkit C, Thuvasethakul P. Anatomy and internal topography of the musculocutaneous nerve: the nerves to the biceps and brachialis muscle. *J Hand Surg Am*. 1998;23(2):250-255. doi:10.1016/S0363-5023(98)80122-6
3. Aszmann OC, Dellon AL. The internal topography of the axillary nerve: an anatomic and histologic study as it relates to microsurgery. *J Reconstr Microsurg*. 1996;12(6):359-363. doi:10.1055/s-2007-1006498
4. Moore AM, Phillips BZ, Mackinnon SE. Nerve Transfers to Improve Upper Extremity Function. In *Pain, Treatment, Injury, Disease and Future Directions*. Vol. 2. Elsevier. 2015. p. 275-306 <https://doi.org/10.1016/B978-0-12-802653-3.00068-3>
5. Zancolli E., Cozzi EP. *Atlas of surgical anatomy of the hand*. New York: Churchill Livingstone;1992